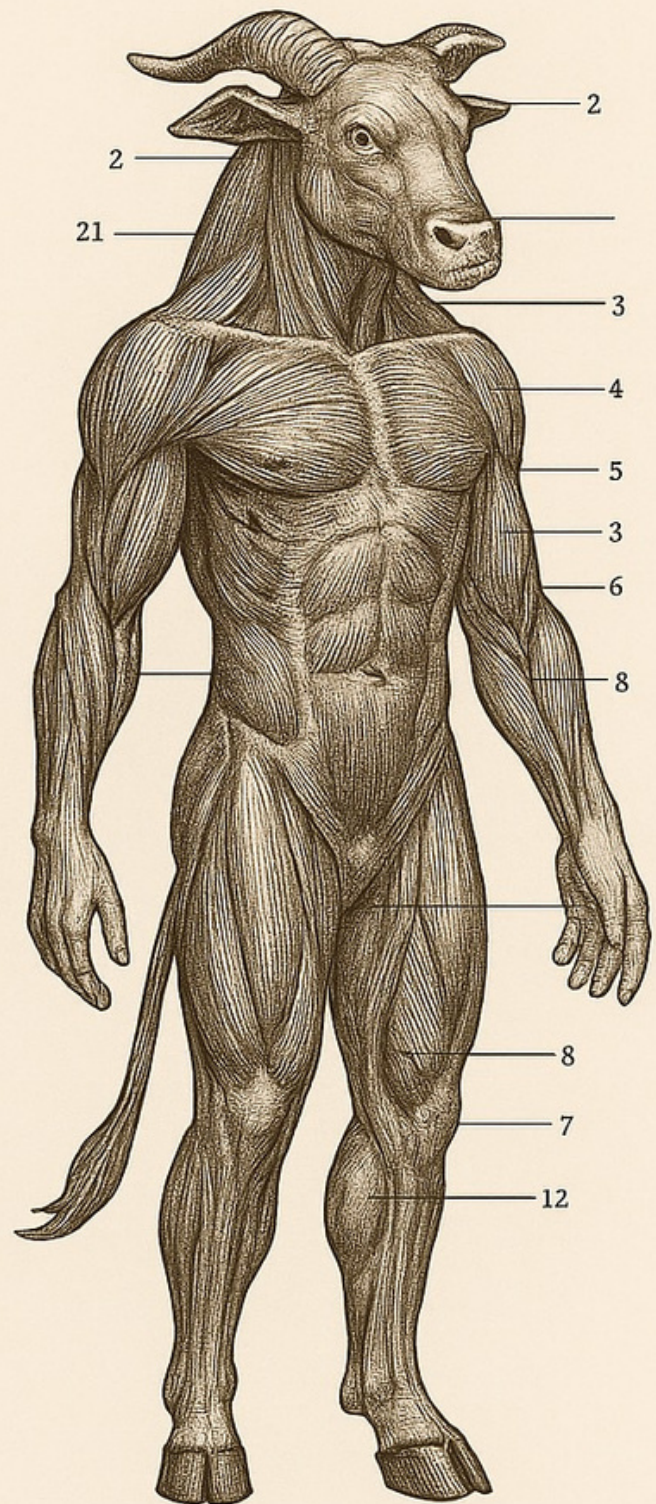
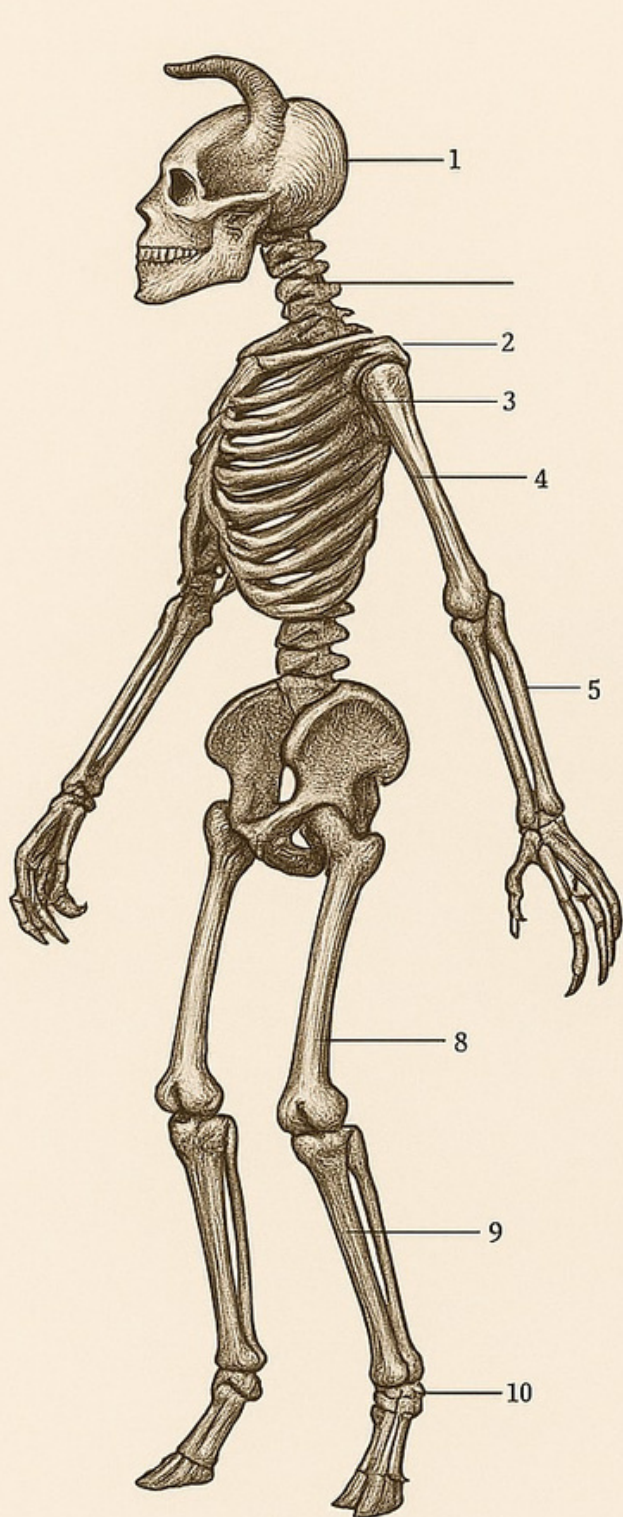
Minotaurus Asterionus

- 1- Occipitalis frontalis
- 2-Sternocleidomastoideus
- 3-Deltoideus major
- 4-Deltoideus minor
- 5-Latissimus dorsi
- 8-Sartorius (pars superior)
- 9-Masseter
- 10-Sartorius (pars inferior)

- 2-Zygomaticus
- 3-Deltoideus major
- 4-Deltoideus minor
- 5-Latissimus dorsi
- 6-Sartorius
- 7 - Latissimus dorsi (pars inferior)
- 8-Obliquus externus abdominis
- 12-Masseter
- 21-Gluteus maximus



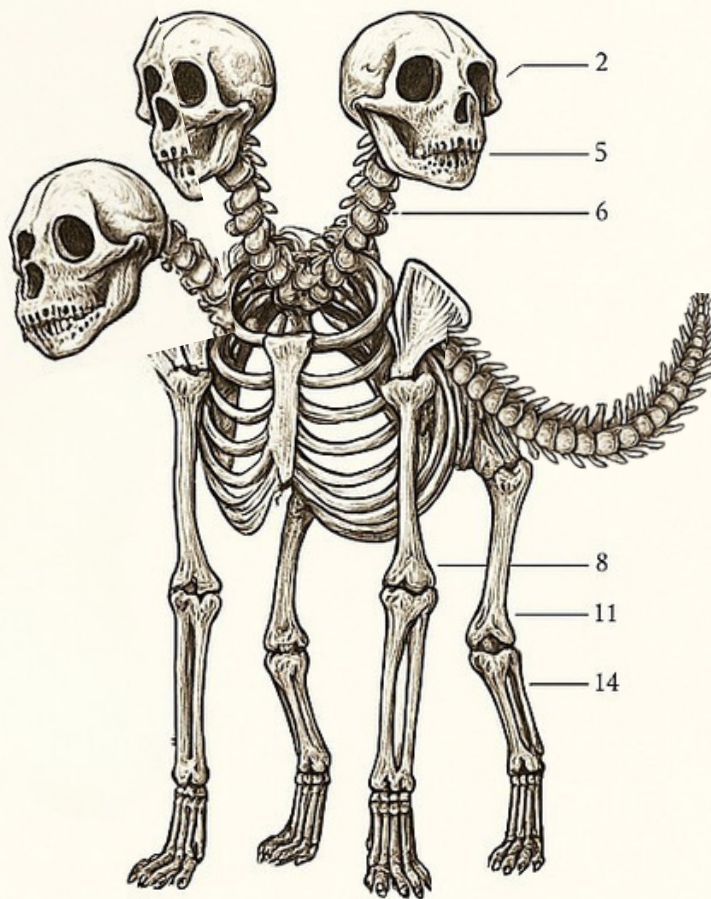

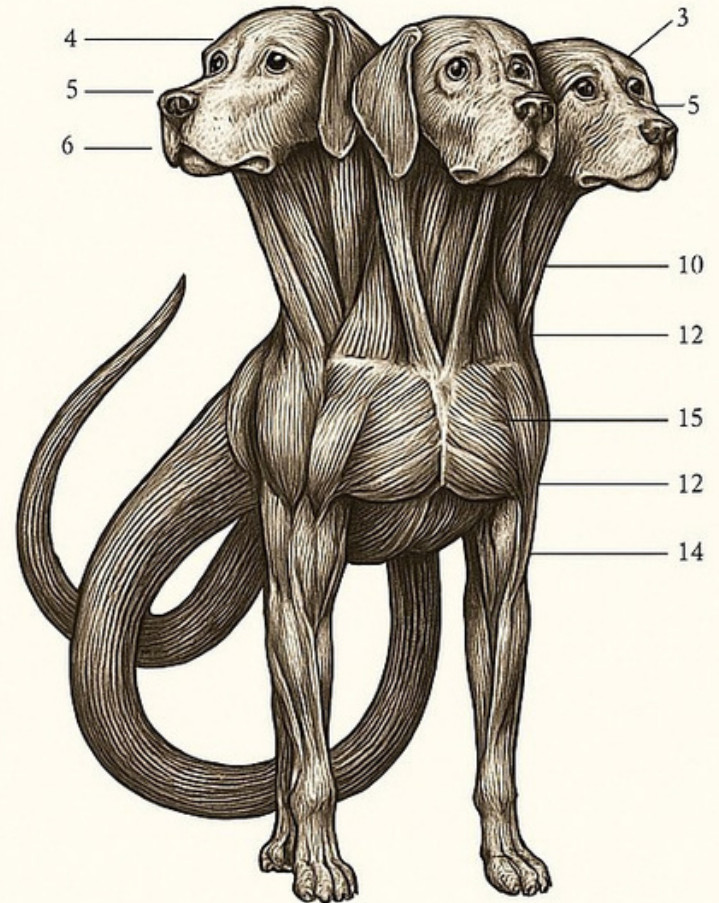

Canis Hadeis

- 1- Occipitalis frontalis
- 2-Sternocleidomastoideus
- 3-Deltoideus major
- 4-Deltoideus minor
- 5-Latissimus dorsi
- 8-Sartorius (pars superior)
- 9-Masseter
- 10-Sartorius (pars inferior)

- 2-Zygomaticus
- 3-Deltoideus major
- 4-Deltoideus minor
- 5-Latissimus dorsi
- 6-Sartorius
- 7 - Latissimus dorsi (pars inferior)
- 8-Obliquus externus abdominis
- 12-Masseter
- 21-Gluteus maximus



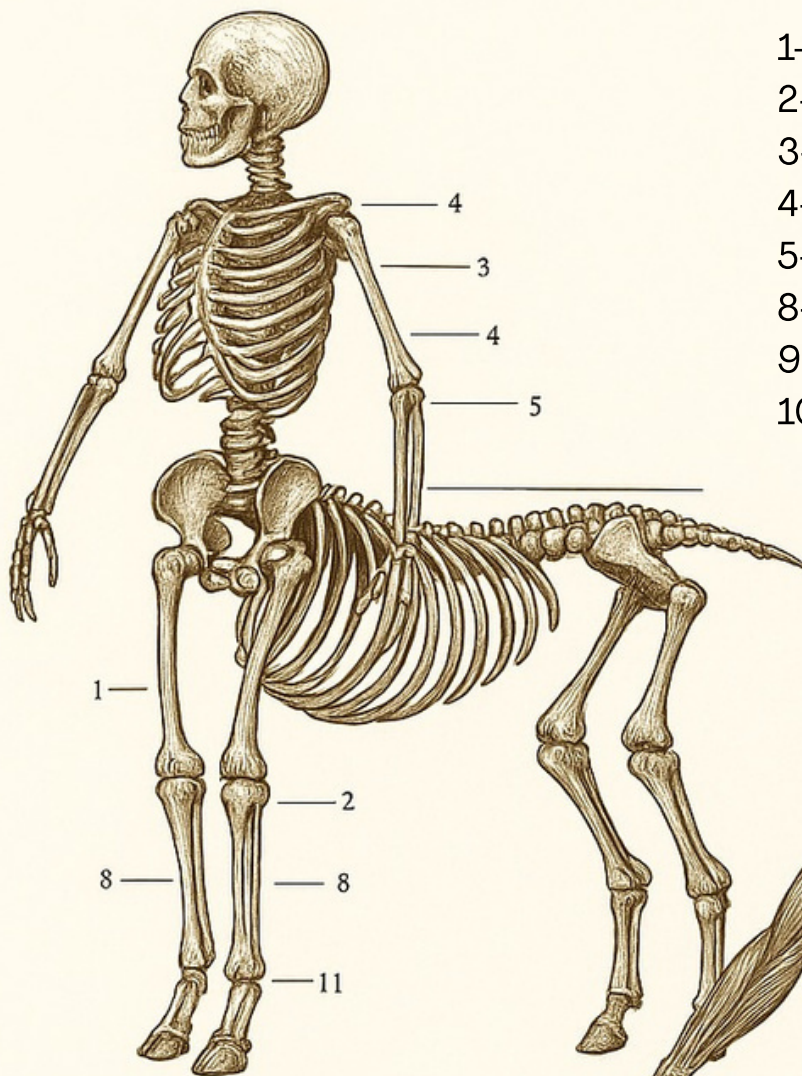

- 1- Occipitalis frontalis
- 2- Sternocleidomastoideus
- 3- Deltoideus major
- 4- Deltoideus minor
- 5- Latissimus dorsi
- 8- Sartorius (pars superior)
- 9- Masseter
- 10- Sartorius (pars inferior)



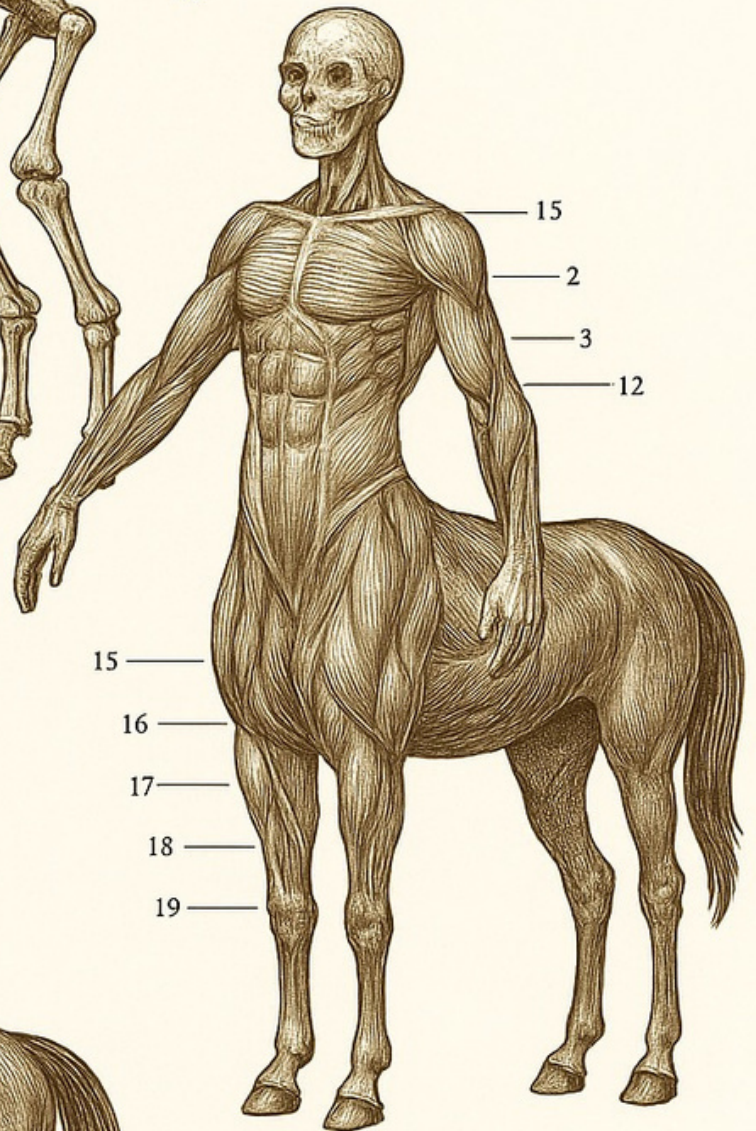

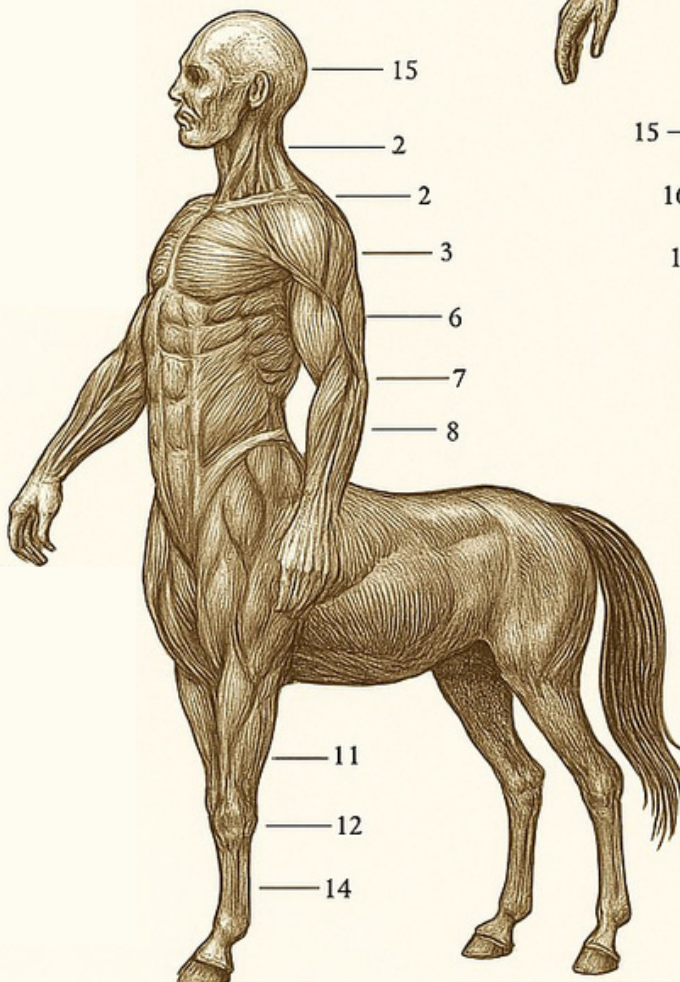

- 2- Zygomaticus
- 3- Deltoideus major
- 4- Deltoideus minor
- 5- Latissimus dorsi
- 6- Sartorius
- 7- Latissimus dorsi (pars inferior)
- 8- Obliquus externus abdominis

CENTAURUS CABALLUS

- 2-Zygomaticus
- 3-Deltoideus major
- 4-Deltoideus minor
- 5-Latissimus dorsi
- 6-Sartorius
- 7 - Latissimus dorsi (pars inferior)
- 8-Obliquus externus abdominis
- 12-Masseter
- 21-Gluteus maximus

CHIMERA

- 1- Occipitalis frontalis
- 2-Sternocleidomastoideus
- 3-Deltoideus major
- 4-Deltoideus minor
- 5-Latissimus dorsi
- 8-Sartorius (pars superior)
- 9-Masseter
- 10-Sartorius (pars inferior)

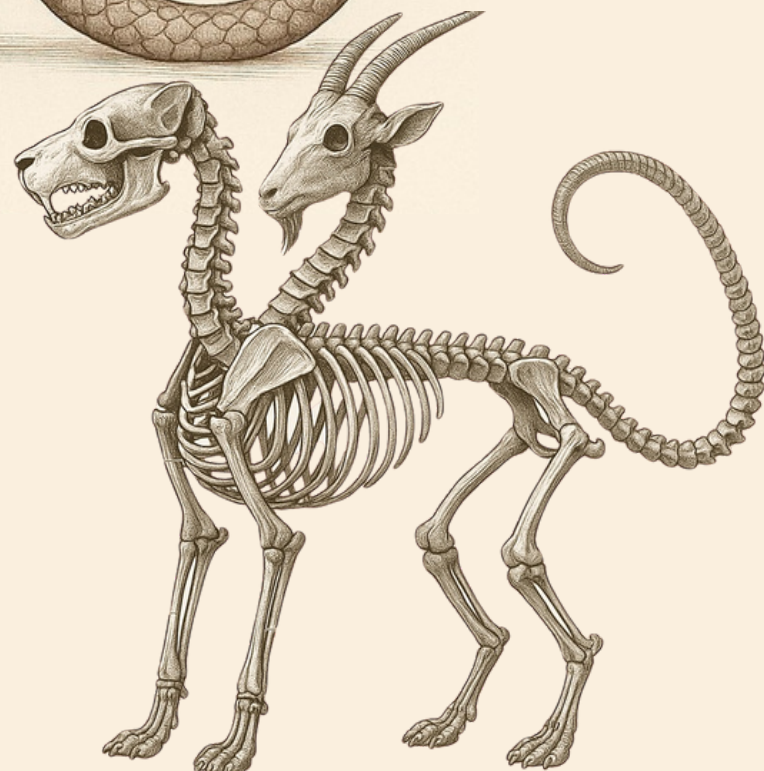

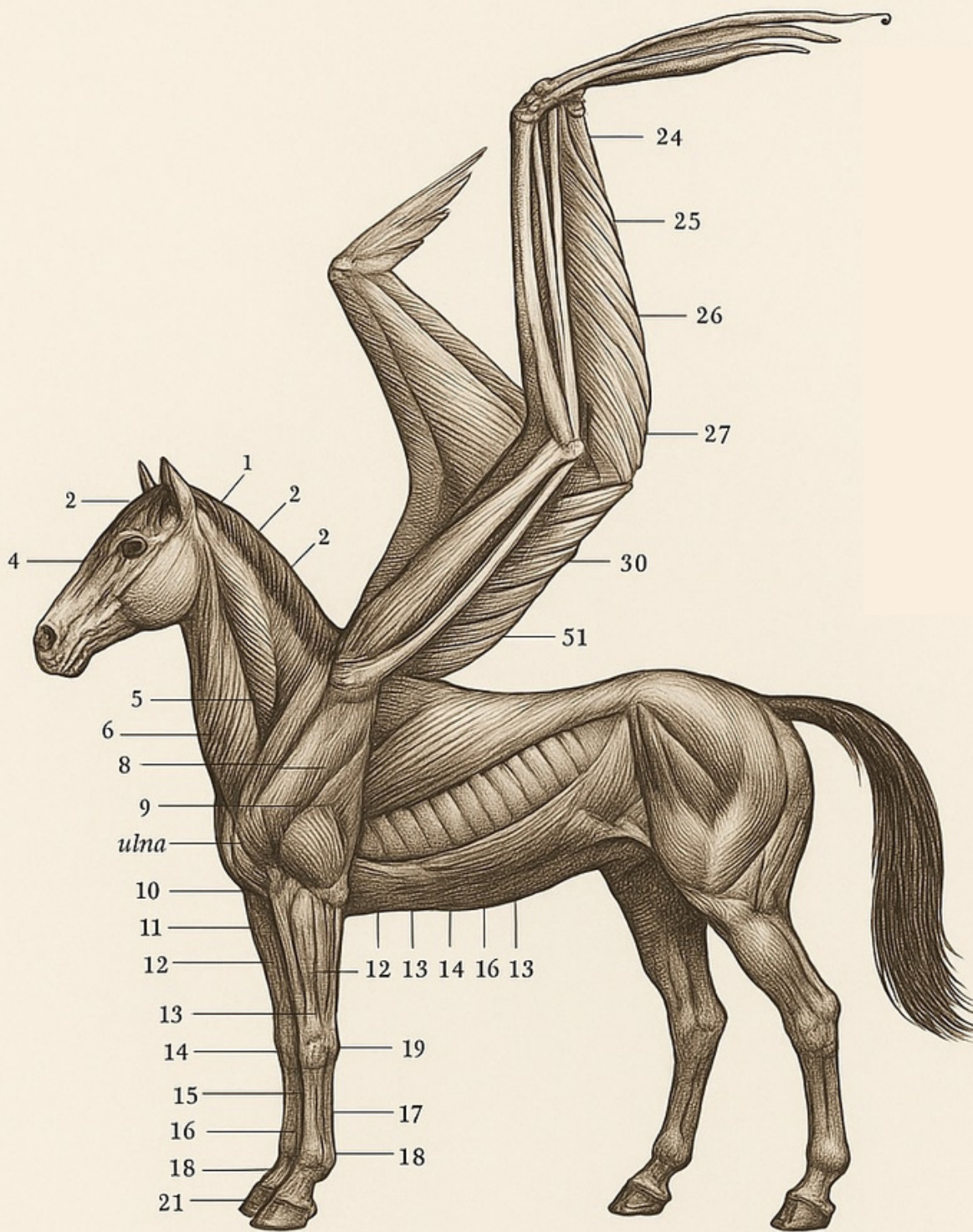

PEGASUS GORGONIS

- 1- Occipitalis frontalis
- 2- Sternocleidomastoideus
- 3- Deltoideus major
- 4- Deltoideus minor
- 5- Latissimus dorsi
- 8- Sartorius (pars superior)
- 9- Masseter
- 10- Sartorius (pars inferior)

- 2- Zygomaticus
- 3- Deltoideus major
- 4- Deltoideus minor
- 5- Latissimus dorsi
- 6- Sartorius
- 7- Latissimus dorsi (pars inferior)
- 8- Obliquus externus abdominis
- 12- Masseter
- 21- Gluteus maximus



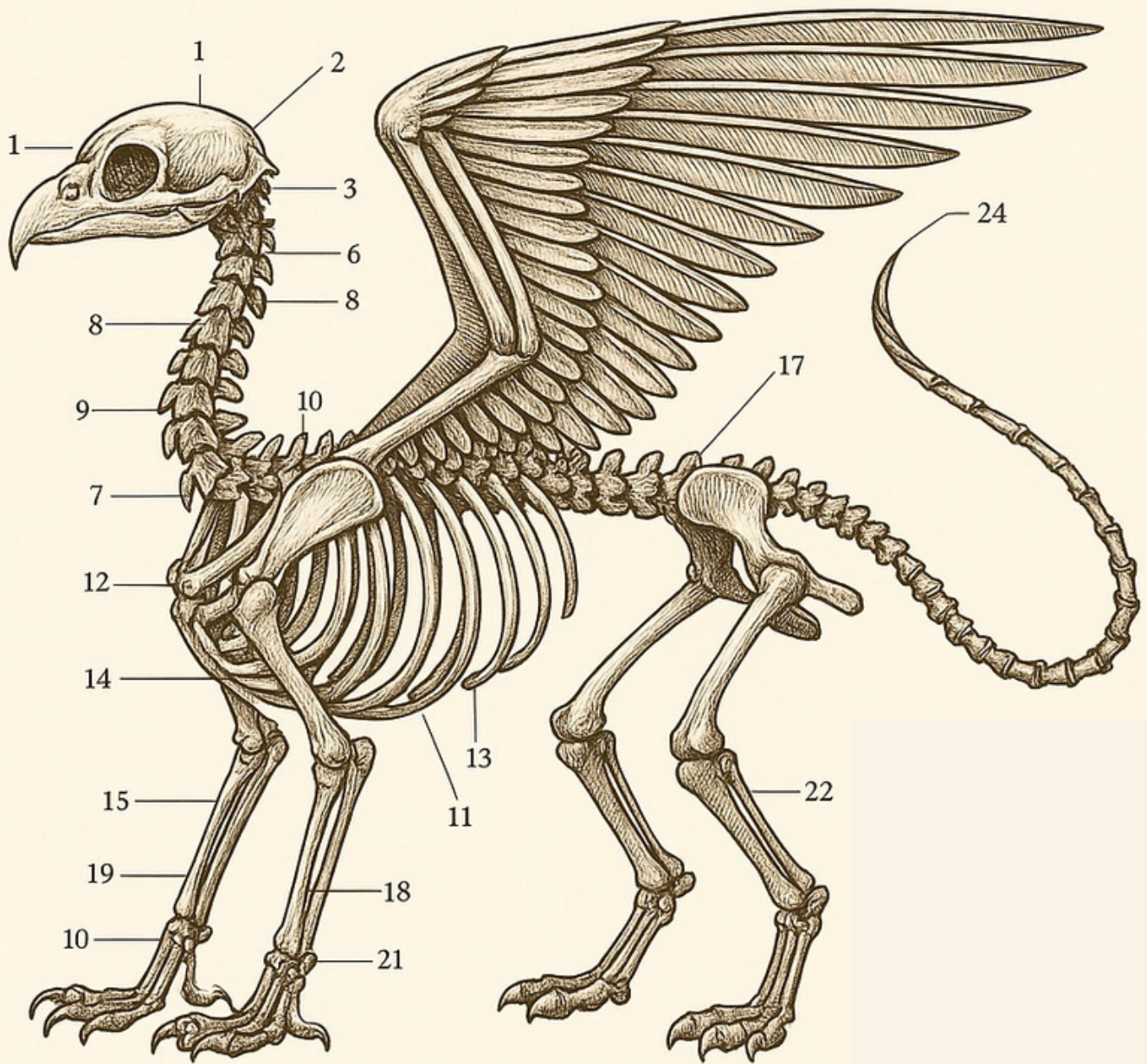

Gryphus fabulosus

- 1- Occipitalis frontalis
- 2- Sternocleidomastoideus
- 3- Deltoideus major
- 4- Deltoideus minor
- 5- Latissimus dorsi
- 6- Sartorius
- 8- Sartorius (pars superior)
- 9- Masseter
- 10- Sartorius (pars inferior)



- 2- Zygomaticus
- 3- Deltoideus major
- 4- Deltoideus minor
- 5- Latissimus dorsi
- 6- Sartorius
- 7 - Latissimus dorsi (pars inferior)
- 8- Obliquus externus abdominis
- 12- Masseter
- 21- Gluteus maximus

Oceani Siranea



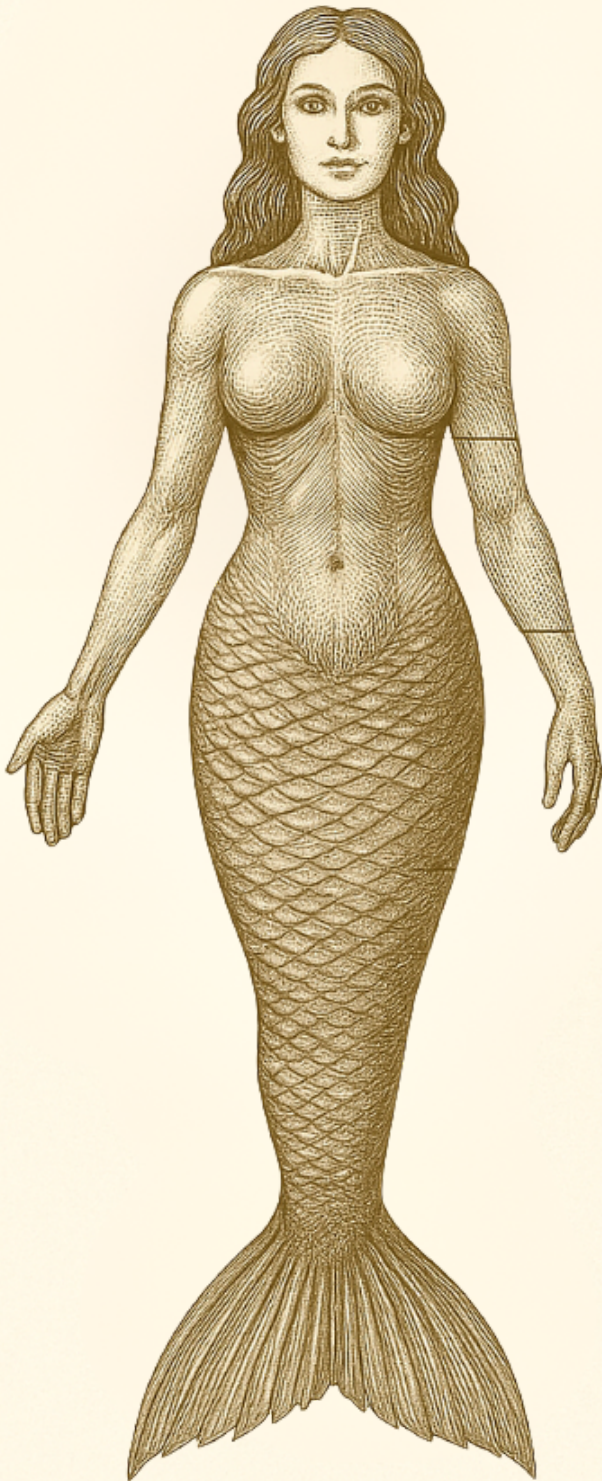

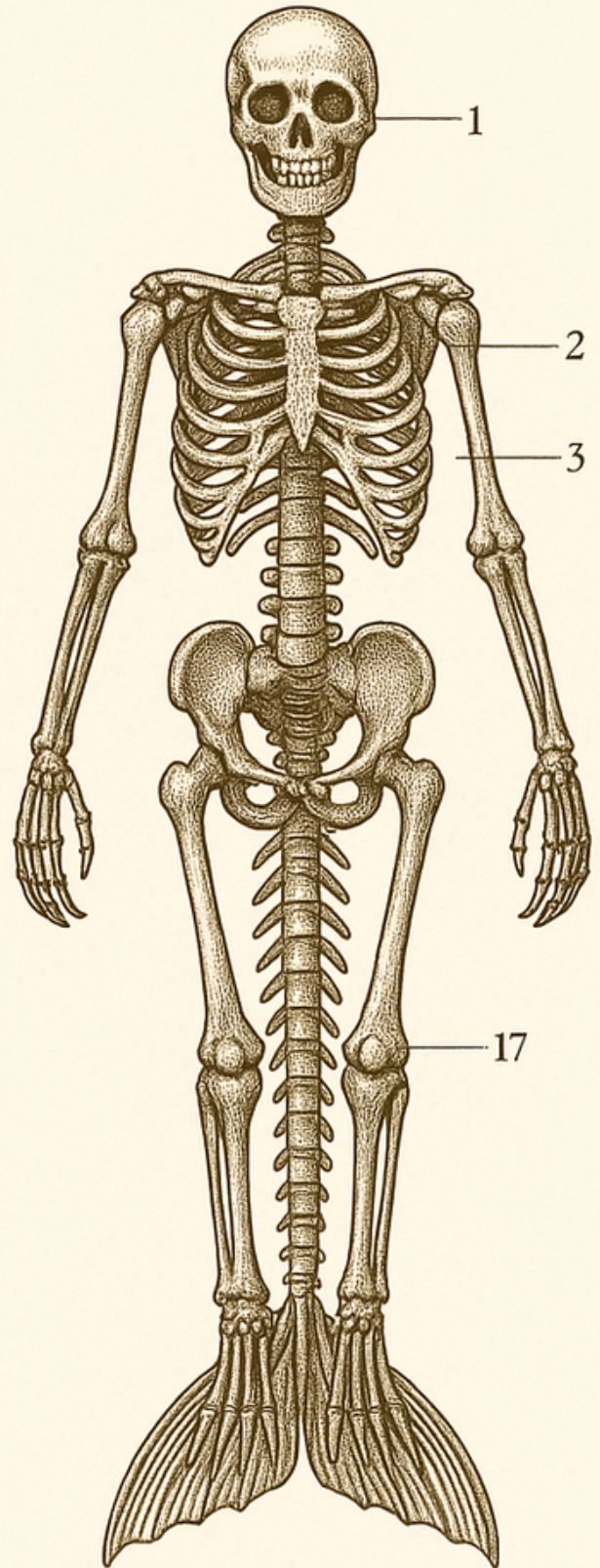

- 1- Occipitalis frontalis
- 2-Sternocleidomastoideus
- 3-Deltoideus major
- 4-Deltoideus minor
- 5-Latissimus dorsi
- 8-Sartorius (pars superior)
- 9-Masseter
- 10-Sartorius (pars inferior)

- 2-Zygomaticus
- 3-Deltoideus major
- 4-Deltoideus minor
- 5-Latissimus dorsi
- 6-Sartorius
- 7 - Latissimus dorsi (pars inferior)
- 8-Obliquus externus abdominis
- 12-Masseter
- 21-Gluteus maximus